

## PDF hosted at the Radboud Repository of the Radboud University Nijmegen

The following full text is a publisher's version.

For additional information about this publication click this link.

<http://hdl.handle.net/2066/153915>

Please be advised that this information was generated on 2021-04-11 and may be subject to change.

## STEMI or non-STEMI: that is the question

Cyril Camaro · Menko-Jan de Boer

Published online: 4 March 2015

© The Author(s) 2015. This article is published with open access at Springerlink.com

**Abstract** Acute coronary syndromes are usually classified on the basis of the presence or absence of ST elevation on the ECG: ST-elevation myocardial infarction or non-ST-elevation myocardial infarction (NSTEMI) patients with acute myocardial infarction (AMI) need immediate therapy, without unnecessary delay and primary percutaneous coronary intervention (PPCI) should preferably be performed within 90 min after first medical contact. However, in AMI patients without ST-segment elevation (pre) hospital triage for immediate transfer to the catheterisation laboratory may be difficult. Moreover, initial diagnosis and risk stratification take place at busy emergency departments and chest pain units with additional risk of ‘PPCI delay’. Optimal timing of angiography and revascularisation remains a challenge. We describe a patient with NSTEMI who was scheduled for early coronary angiography within 24 h but retrospectively should have been sent to the cath lab immediately because he had a significant amount of myocardium at risk, undetected by non-invasive parameters.

**Keywords** ST-segment elevation myocardial infarction · Non ST-segment elevation myocardial infarction · Acute coronary syndrome · Primary percutaneous coronary intervention · Risk stratification

### Case

A 70-year-old male was diagnosed with non-ST-elevation myocardial infarction (NSTEMI) without signs of haemo-

dynamic compromise and intermediate GRACE risk scores (Fig. 1a). Initial cardiac biomarkers were elevated with a creatine kinase of 1236 U/l and positive high sensitive troponin of 787 ng/l. He was scheduled for coronary angiography within 24 h. One and a half hours after admission the pain had not resolved despite medical therapy, and it was decided to perform immediate angiography. To our surprise, occlusion of a large left anterior descending artery (LAD) was found with collaterals from the right coronary artery. Subsequent successful percutaneous coronary intervention of the LAD was performed (Fig. 1b and c). The procedure was successful with TIMI-3 flow and myocardial blush grade 3. After the procedure the patient remained free of symptoms and during further observation no complications occurred.

### Conclusion

ST-segment elevation only may not always reflect ongoing ischaemia and we should no longer focus on the presence or absence of ST-segment elevation as a reliable criteria to proceed or to postpone urgent angiography and/or reperfusion therapy [1, 2]. Future studies should focus on the NSTEMI ACS algorithm and its identification of high-risk patients who may benefit from urgent coronary angiography and subsequent revascularisation [3, 4, 5]. In our opinion, the acute myocardial infarction classification based on ST elevation alone should be reconsidered.

**Funding** None.

**Conflict of interest** None declared.

**Open Access** This article is distributed under the terms of the Creative Commons Attribution License which permits any use, distribution, and reproduction in any medium, provided the original author(s) and the source are credited.

C. Camaro (✉) · M.-J. de Boer  
Department of Cardiology, Section Interventional Cardiology,  
Radboud University Medical Center,  
PO Box 9101, 6500 HB Nijmegen, The Netherlands  
e-mail: cyril.camaro@radboudumc.nl

**Figure 1** **a** Electrocardiogram on admission. 25 mm/s, 10 mm/mV. **b** Left coronary artery in RAO caudal angulation. Before intervention. **c** Left anterior descending artery in RAO cranial view. After PCI with implantation of a 3.5 mm drug-eluting stent



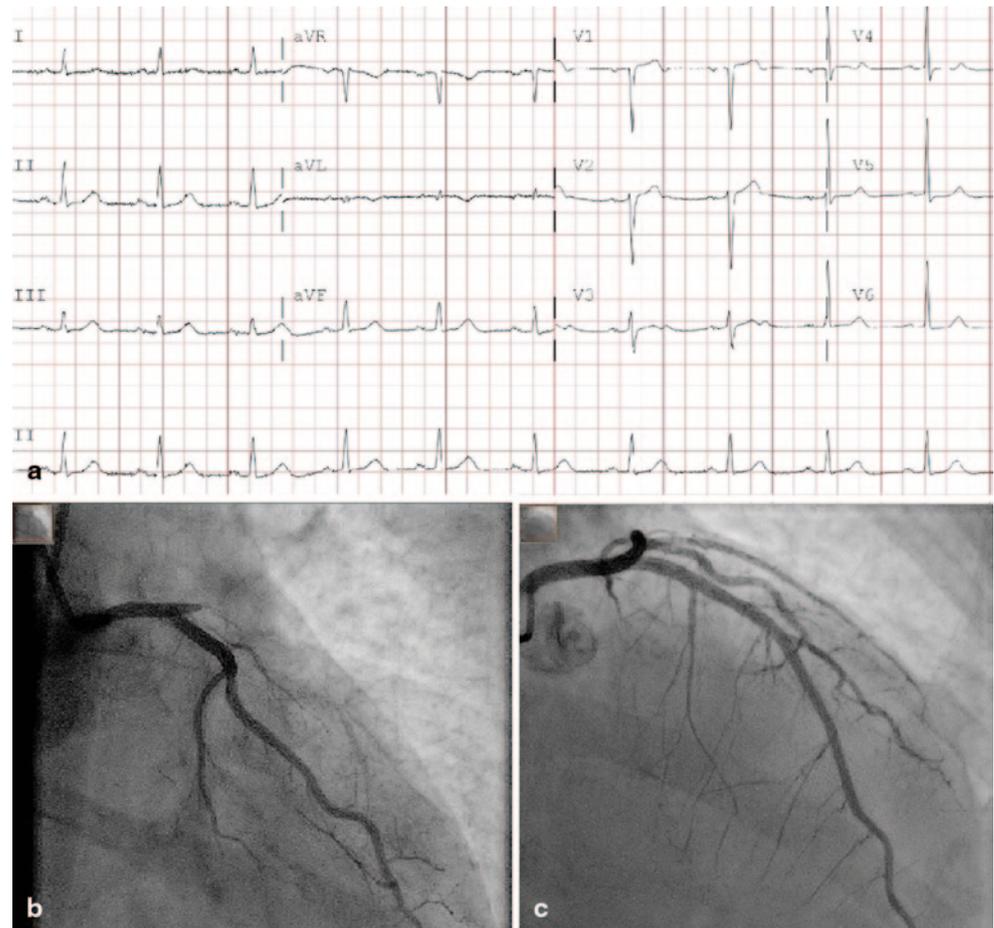

## References

1. Steg PG, James SK, Atar D, Task Force on the management of ST-segment elevation acute myocardial infarction of the European Society of Cardiology (ESC) et al. ESC Guidelines for the management of acute myocardial infarction in patients presenting with ST-segment elevation. *Eur Heart J* 2012;33:2569–619
2. Hamm CW, Bassand JP, Agewall S et al. ESC Guidelines for the management of acute coronary syndromes in patients presenting without persistent ST-segment elevation. The Task Force for the management of acute coronary syndromes (ACS) in patients presenting without persistent ST-segment elevation of the European Society of Cardiology. *Eur Heart J* 2011;32:2999–3054
3. Mehta SR, Granger CB, Boden WE et al. Early versus delayed invasive intervention in acute coronary syndromes. *N Engl J Med* 2009;360:2165–75
4. Rasoul S, Ottervanger JP, Dambrink JH et al. Are patients with non-ST elevation myocardial infarction undertreated? *BMC Cardiovasc Disord* 2007;7:8
5. Rasoul S, de Boer MJ, Suryapranata H et al. Circumflex artery-related acute myocardial infarction: limited ECG abnormalities but poor outcome. *Neth Heart J* 2007;15:286–90