

PDF hosted at the Radboud Repository of the Radboud University Nijmegen

The following full text is a publisher's version.

For additional information about this publication click this link.

<http://hdl.handle.net/2066/119600>

Please be advised that this information was generated on 2021-09-23 and may be subject to change.

The Cerebellum Link to Neuroticism: A Volumetric MRI Association Study in Healthy Volunteers

Dennis J. L. G. Schutter^{1,2*}, P. Cédric M. P. Koolschijn^{2,3}, Jiska S. Peper^{2,3}, Eveline A. Crone^{2,3}

1 Experimental Psychology, Helmholtz Institute, Utrecht University, Utrecht, The Netherlands, **2** Institute of Psychology, Leiden University, Leiden, The Netherlands, **3** Leiden Institute for Brain and Cognition, Leiden, The Netherlands

Abstract

Prior research suggests an association between reduced cerebellar volumes and symptoms of depression and anxiety in patients with mood disorders. However, whether a smaller volume in itself reflects a neuroanatomical correlate for increased susceptibility to develop mood disorders remains unclear. The aim of the present study was to examine the relationship between cerebellar volume and neurotic personality traits in a non-clinical subject sample. 3T Structural magnetic resonance imaging scans were acquired, and trait depression and anxiety scales of the revised NEO personality inventory were assessed in thirty-eight healthy right-handed volunteers. Results showed that cerebellar volume corrected for total brain volume was inversely associated with depressive and anxiety-related personality traits. Cerebellar gray and white matter contributed equally to the observed associations. Our findings extend earlier clinical observations by showing that cerebellar volume covaries with neurotic personality traits in healthy volunteers. The results may point towards a possible role of the cerebellum in the vulnerability to experience negative affect. In conclusion, cerebellar volumes may constitute a clinico-neuroanatomical correlate for the development of depression- and anxiety-related symptoms.

Citation: Schutter DJLG, Koolschijn PCMP, Peper JS, Crone EA (2012) The Cerebellum Link to Neuroticism: A Volumetric MRI Association Study in Healthy Volunteers. PLoS ONE 7(5): e37252. doi:10.1371/journal.pone.0037252

Editor: Leonardo Fontenelle, Institute of Psychiatry at the Federal University of Rio de Janeiro, Brazil

Received: January 25, 2012; **Accepted:** April 18, 2012; **Published:** May 17, 2012

Copyright: © 2012 Schutter et al. This is an open-access article distributed under the terms of the Creative Commons Attribution License, which permits unrestricted use, distribution, and reproduction in any medium, provided the original author and source are credited.

Funding: This work was supported by Netherlands Organization for Scientific Research (NWO) Innovational research grants 452-07-012 (DS) and 451-10-007 (JP), and an European Research Council (ERC) starting grant 2010-StG-263234 (EC). The funders had no role in study design, data collection and analysis, decision to publish, or preparation of the manuscript.

Competing Interests: The authors have declared that no competing interests exist.

* E-mail: d.schutter@uu.nl

Introduction

The idea that the cerebellum may also be involved in cognition and emotion was already examined in the 1970s [1,2], but it was not until the seminal work published by Schmahmann and Sherman in 1998 that the traditional view of cerebellum involvement being limited to motor-related functions was challenged [3]. Even though mechanistic explanations concerning the role of the cerebellum in non-motor related functions are still hypothetical of nature, it has been proposed that the cerebellum is a structure implicated in timing and monitoring functions [4], and plays a role in the integration of somatic and visceral information [5]. This broader conceptual view is further supported by studies showing reduced emotion regulation capacities following inhibitory repetitive transcranial magnetic stimulation to the cerebellum in healthy volunteers [6]. This finding concurs with patients with cerebellar damage showing impairments in the regulation of behavior [3]. In further support, structural abnormalities of the cerebellum in psychiatric disorders characterized by emotion dysregulation have also been found. In actual fact, volumetric reductions of the cerebellum have been reported for patients with unipolar depressive disorder [7,8], and patients with anxiety disorder [9]. However, no differences between depressed patients and healthy controls have also been reported [10].

The cerebellum has mono- and disynaptic projections to the limbic system and the frontal cortex respectively, and receives afferent feedback via the pontine nuclei of the brainstem, which offers a neuroanatomical foundation for cerebellar involvement in

the regulation of mood [11]. In agreement, a recent structural brain imaging study found an inverse relationship between cerebellar volume corrected for total brain and self-reported depressive mood and anxiety in a community sample of subjects fulfilling diagnostic criteria for post-traumatic stress-syndrome [12]. Interestingly, this study provided evidence for a relationship between early-life traumatic experience and cerebellar volume in adulthood. Despite this relation it remains unclear whether reductions of cerebellar volumes may in fact constitute a structural neuroanatomical vulnerability factor for the development of mood disorders. To address this issue a 3T structural magnetic resonance imaging (MRI) association study was conducted to test the hypothesis that cerebellar volume inversely correlates with neurotic personality traits in healthy volunteers.

Materials and Methods

Participants

Thirty-eight healthy male ($n = 18$) and female ($n = 20$) right-handed volunteers, mean age \pm SD, 21 ± 2 years, were recruited by local advertisement. None of the volunteers had a history of psychiatric or neurological conditions and participants were screened for MRI contraindications. One male participant indicated the use of recreational drugs and was excluded from the study. History of alcohol consumption (in years) and tobacco smoking was inquired to examine the possible influence of alcohol and smoking on cerebellar volumes [13,14], but see [15]. Participants were naïve to the aim of the study and paid for

participation. Written informed consent was obtained from all participants. The study was approved by the local ethical review board of Leiden University, Leiden, the Netherlands, and carried out in accordance with the standards set by the Declaration of Helsinki (Seoul Amendments).

Personality assessment

The personality traits related to anxiety and depression were rated with the Dutch version of the two corresponding 8-item subscales of the revised NEO Personality Inventory (NEO-PI-R) [16,17]. The subscale anxiety indexes personality characteristics associated with the experience of nervousness, tension, fear and worry. The subscale depression indexes personality characteristics related to the susceptibility of individuals to experience feelings of guilt, sadness, hopelessness and loneliness. Both subscales correlate to neuroticism, emotional instability and subjective feelings of inadequacy [17], and associated with increased risk of developing mood disorders such as depression and anxiety [18].

MRI acquisition and preprocessing

Scanning was performed on a 3T Achieva whole body scanner (Philips, Best, The Netherlands) at Leiden University Medical Center. A high-resolution 3D T1-FFE scan was obtained (TR = 9.760 ms; TE = 4.59 ms, flip angle = 8 degrees, 140 slices, $0.875 \times 0.875 \times 1.2 \text{ mm}^3$ voxels, FOV = $224 \times 168 \times 177 \text{ mm}^3$) with a total scan duration of 296 s. All T1 scans were reviewed and cleared by a radiologist. No anomalous findings were reported. MRI scans were individually checked on motion artifacts or other sources of signal loss.

Total brain and cerebellar gray and white matter volumes were measured automatically using the software FreeSurfer version 5.0 (<http://surfer.nmr.mgh.harvard.edu>) [19–21]. Briefly, processing consisted of removal of non-brain tissue [22], and automatic segmentation of (sub)cortical gray matter structures [23]. This procedure automatically assigns a neuroanatomical label to each voxel in an MRI volume, based on probabilistic information automatically estimated from a manually labeled training set. First, the image is rigid body registered to a probabilistic brain atlas followed by non-linear morphing to the atlas. Manually segmented images were previously used to create statistics about how likely a particular label is at any given location in the brain. This serves as a Bayesian prior for estimating the label of a given voxel in a given patient's brain image based on the maximum a posteriori probability. The segmentation uses three pieces of information to disambiguate labels: (1) the prior probability of a given tissue class occurring at a specific atlas location, (2) the likelihood of the image intensity given that tissue class, and (3) the probability of the local spatial configuration of labels given the tissue class. The technique has previously been shown to be comparable in accuracy to manual labeling [23]. Finally, all cerebellar segmentations were visually inspected for accuracy prior to inclusion in the group analysis. Figure 1 depicts an example of a representative anatomical T1-weighted scan that was used for automated volume extraction.

Statistical analyses

Normality of the data was checked by running the Kolmogorov Smirnov (KS) test and through inspection of the kurtosis and skewness of the distribution. Data were considered to be normally distributed when the KS test was not significant and the kurtosis and skewness values fell between -1 and $+1$. Depending on the outcome of these analyses parametric Pearson's product-moment correlations or non-parametric Spearman's rank correlations were performed to test our primary hypothesis of an inverse association

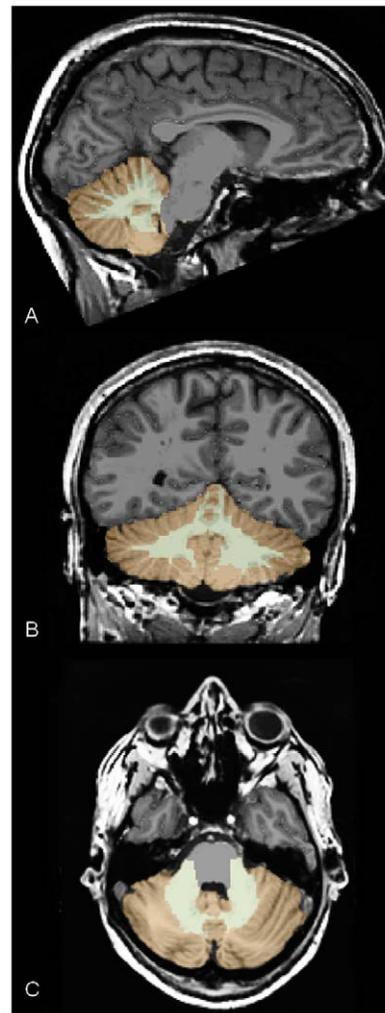

Figure 1. Representative example of sagittal (A), coronal (B), and axial (C) slice of the cerebellum from a participant as segmented by FreeSurfer. Color legend: brown – cerebellum gray matter; light brown – cerebellum white matter.

doi:10.1371/journal.pone.0037252.g001

between total brain corrected cerebellar volume and neurotic personality traits. The influence of total brain volume and history of alcohol consumption was examined through partial correlations. The possible influence of smoking ($n = 6$) was examined by comparing cerebellum volumes and neurotic personality traits with non-smokers ($n = 29$) using a Mann-Whitney U test for two independent samples. The alpha level of significance was set at 0.05 (two-tailed). In case of significant associations between cerebellar volume and depression and anxiety scores, the contributions of total gray and white matter were explored in a second series of correlations. Finally, a statistical difference test between dependent correlations was performed.

Results

Data of two male participants were discarded due to excessive head movements during scanning. For the remaining thirty-five participants, the depression (mean \pm SD, 25.3 ± 6.1) and anxiety scores (mean \pm SD, 25.3 ± 6.7) were comparable to the depression (mean \pm SD, 23.7 ± 5.4) and anxiety scores (mean \pm SD, 24.5 ± 5.5) scores found in the general population ($n = 1305$)

[17]. The KS tests did not yield significant effects on the volumetric and personality variables (all p -values >0.35). Kurtosis and skewness values of the variables ranged between -0.85 and 0.52 . These results indicate that the data followed a normal distribution and Pearson's product-moment correlations were performed.

The anticipated inverse correlations between total cerebellar volume (mean \pm SD, 125.3 ± 11.3) and anxiety score, $r(33) = -0.35$, $p = 0.04$, and between total cerebellum volume and depression score, $r(33) = -0.40$, $p = 0.02$, were found. After correction for total brain volume correlations remained significant between total cerebellar volume and anxiety score, $r(32) = -0.56$, $p = 0.001$, and depression score, $r(32) = -0.38$, $p = 0.03$. Notably, partialling out years of alcohol consumption did not affect the presently observed correlations (corrected r -values >0.37 , p -values <0.03). No differences were found between smokers and non-smokers on cerebellar volume, $Z = -0.70$, $p = 0.51$, depression scores, $Z = -0.68$, $p = 0.5$, and anxiety scores, $Z = -0.99$, $p = 0.33$. Figure 2 shows the scatter plots of the significant associations between total brain corrected cerebellar volume and anxiety score (A) and between total brain corrected cerebellar volume and depression score (B) are shown. The additional exploratory correlations revealed significant associations between cerebellar gray matter volume (mean \pm SD, 91.3 ± 9.3) and anxiety, $r(33) = -0.32$, $p = 0.06$, and depression, $r(33) = -0.35$, $p < 0.04$. For cerebellar white matter volume (mean \pm SD, 34.0 ± 4.1) the association with anxiety score was not significant, $r(33) = -0.23$, $p = 0.19$, whereas the association with depression score reached borderline significance, $r(33) = -0.32$, $p = 0.06$. Finally, the statistical difference tests for dependent correlations of the gray and white matter correlation coefficients did not demonstrate significant differences between gray and white matter contributions (t -values <0.60 , p -values >0.59).

Discussion

The aim of this study was to test the hypothesis that smaller cerebellar volumes may constitute a vulnerability factor for the development of mood disorders. In line with our expectations, results showed that cerebellar volume was inversely related to depression and anxiety scores in healthy volunteers, demonstrating, for the first time, a neuroanatomical linkage between cerebellar volume and neurotic personality traits in a non-clinical sample. No differences between gray and white matter volumes in explaining the volumetric relation with depression and anxiety were found, indicating that both gray and white matter contribute equally in explaining the relation between cerebellar volume and neurotic personality traits. However, it should be noted that demonstrating an absence of a statistical difference between gray and white matter does not indefinitely prove that no distinctions between gray and white matter exist.

Our findings extend earlier results of clinical studies that found associations between cerebellar volumes and depression- and anxiety-related disorders. Also, our data complement functional neuroimaging studies showing changes in cerebellar blood flow during the experience of negative mood states [24], by adding a structural correlate to the link between cerebellum and personality traits. Furthermore, increasing evidence points towards a topographic organization of cerebellar functions. The vermis is proposed to be more directly coupled to affective processes, whereas the posterior cerebellar hemispheres are more involved in processes associated with cognitive behavior. On the notion that the experience of depression and anxiety can be considered a phenomenon particularly associated with impaired regulation of

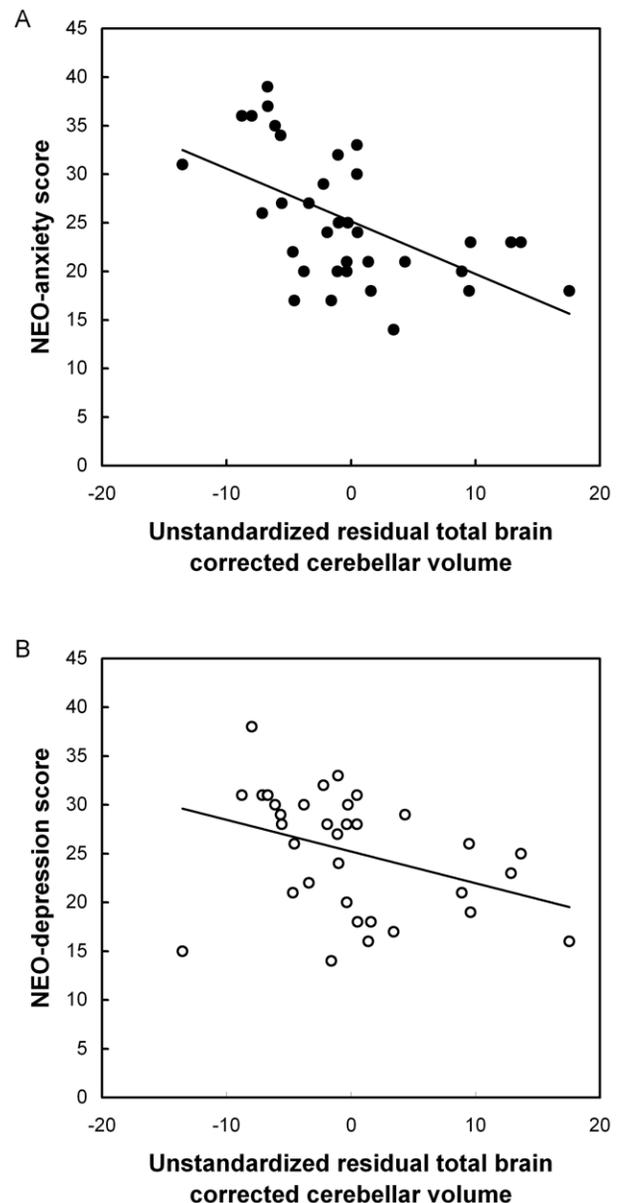

Figure 2. Unstandardized residuals of cerebellum volume corrected for total brain volume are inversely associated with the NEO-PI-R anxiety (A) and depression score in healthy volunteers (B).

doi:10.1371/journal.pone.0037252.g002

negative affect, then one would expect stronger associations with the posterior lobules of the cerebellar hemispheres. From this viewpoint, neurotic personality traits may be associated with the aberrant cerebellar modulation of cognitive loops in the cerebral cortex. Moreover, neuroimaging studies have shown activation of midline structures including the vermis in response to the experience of negative affect [25], suggestive for a relation more closely linked to the vermal part of the cerebellum. Given the fact that the experience of depression and anxiety involves complex interactions between cognitive and affective processes is it not unlikely that the cerebellum as a whole is involved. In sum, on the basis of the present findings further studies on the functional decomposition of the cerebellar processes underlying depression and anxiety seem worthwhile.

Depression and anxiety scores have been suggested to reflect the most salient aspects of the neurotic personality [17] and often correlate, as in this study ($r = 0.64$, $p < 0.001$), which suggests that both traits share common grounds in explaining the neurotic personality type. We speculate that the association between cerebellar volumes and neuroticism may be more closely tied to the valence dimension of mood states as subjective arousal levels are generally high during the experience of anxiety and low during the experience of depressive mood. However, the extent to which the current relation is confined to neurotic personality traits remains to be determined.

There is recent evidence showing that cerebellar volumes are also smaller in patients with bipolar disorder [26, but see 27], which suggests that the cerebellum may serve a more general function with respect to the regulation of emotions and mood states. A reason for the inconsistencies concerning cerebellar abnormalities reported across studies may in part be due to the fact that earlier studies used computed tomography and low resolution magnetic resonance imaging to determine cerebellar volumes. These imaging techniques may have been less sensitive to detect volumetric differences or associations between patients and controls. The view that the cerebellum subserves a general regulatory function fits with the proposed idea of the universal cerebellar transform function in which the cerebellum supposedly acts as a comparator of actions and desired outcome to promote internal homeostasis [28]. These actions do not need to exclusively relate to information in the motor domain, but can involve information associated with the cognitive and affective domain as well [25]. Impairments in the modulatory function of the cerebellum may result in the loss of coordination of cognitive and affective information processing streams (i.e., the dysmetria of thought hypothesis), giving rise to phenomenological symptoms of depression and anxiety as a consequence of lower emotion regulation capacities [29]. From this viewpoint, negative mood states can be conceptualized as phenomenological manifestations of disturbed internal homeostasis resulting from certain stressors that initiate action to restore equilibrium [28]. Additional evidence for cerebellar involvement in the processing of negatively valenced emotional stimuli was recently provided by a study in which cerebellar function was manipulated with transcranial direct current stimulation [30].

Moreover, it has been shown that there exists a positive relationship between neuroticism and high levels of the stress-related hormone cortisol [31]. In addition to the findings that high levels of glucocorticoids are associated with depression and

anxiety, volumetric reductions of brain structures containing high density glucocorticoid receptors including the cerebellum in response to chronic stress have been reported as well [32,33]. Alternatively, it is possible that a reduction in cerebellar volume is a secondary effect of the increased cortisol levels. This would imply that the observed interrelations between cerebellar volume and symptoms of depression and anxiety are in fact epiphenomenal associations. However, the monosynaptic efferent connection of the cerebellum to the hypothalamus [34], together with the high corticoid receptor density in the cerebellum [32] may provide a possible physiological feedback mechanism by which the cerebellum regulates hypothalamic activity. In spite of the fact that cortisol levels were not available and the link between cerebellar volumes and negative mood is correlational of nature, our results are nonetheless in agreement with our predictions derived from prior clinical studies of an association between cerebellum and neurotic personality traits [6–9]. Furthermore, the fact that glucocorticoids may negatively impact cerebellar volumes provides a possible corollary for the tendency to experience depression and anxiety. On a more speculative account, the inverse association in healthy volunteers may thus indicate a possible clinico-neuroanatomical substrate for the susceptibility to develop depressive and/or anxiety related disorders. This interpretation would agree with notions of cerebellar involvement in negative affect and impairments in the regulation of emotion following cerebellar damage and the effects of glucocorticoids on cerebellar volume. Future longitudinal studies are however needed to address the issue of cerebellar volume contributing to the development of mood disturbances. Finally, even though the present findings lend further support to the proposed link between the cerebellum and non-motor related functions, at this point the mechanistic insights that could explain this association remain circumstantial and hypothetical of nature.

In conclusion, the present structural MRI study shows that cerebellar volume covaries with neurotic personality traits in healthy volunteers and may point to a possible role of the cerebellum in the vulnerability to experience negative affect and develop mood disorders.

Author Contributions

Conceived and designed the experiments: DS PCK JP EC. Performed the experiments: DS PCK JP EC. Analyzed the data: DS PCK JP EC. Contributed reagents/materials/analysis tools: DS PCK JP EC. Wrote the paper: DS PCK JP EC.

References

- Snider RS, Maiti A (1976) Cerebellar contributions to the Papez circuit. *J Neurosci Res* 2: 133–146.
- Heath RG, Dempsey CW, Fontana CJ, Myers WA (1978) Cerebellar stimulation Effects on septal region, hippocampus and amygdala of cats and rats. *Biol Psychiatry* 13: 501–529.
- Schmahmann JD, Sherman JC (1998) The cerebellar cognitive affective syndrome. *Brain* 121: 561–579.
- Ivry RB, Spencer RM (2004) The neural representation of time. *Curr Opin Neurobiol* 14: 225–232.
- Zhu JN, Yung WH, Kwok-Chong Chow B, Chan YS, Wang JJ (2006) The cerebellar hypothalamic circuits: Potential pathways underlying cerebellar involvement in somatic-visceral integration. *Brain Res Rev* 52: 93–106.
- Schutter DJLG, Van Honk J (2009) The cerebellum in emotion regulation: a repetitive transcranial magnetic stimulation study. *Cerebellum* 8: 28–34.
- Shah SA, Doraiswamy PM, Husain MM, Escalona PR, Na C, et al. (1992) Posterior fossa abnormalities in major depression: A controlled magnetic resonance imaging study. *Acta Psychiatr Scand* 85: 474–479.
- Escalona PR, MacDonald WM, Doraiswamy PM, Fiegel GS, Boyko OB, Ellinwood ER, et al. (1993) Reduction of cerebellar volume in major depression: A controlled MRI study. *Depression* 1: 156–158.
- De Bellis MD, Kuchibhatla M (2006) Cerebellar volumes in pediatric maltreatment related posttraumatic stress disorder. *Biol Psychiatry* 60: 697–703.
- Pillay SS, Yurgelun-Todd DA, Bonello CM, Lafer B, Fava M, et al. (1997) A quantitative magnetic resonance imaging study of cerebral and cerebellar gray matter volume in primary unipolar major depression: Relationship to treatment response and clinical severity. *Biol Psychiatry* 42: 79–84.
- Schutter DJLG, Van Honk J (2005) The cerebellum on the rise in human emotion. *Cerebellum* 4: 290–294.
- Baldaçara L, Jackowski AP, Schoedl A, Pupo M, Andreoli SB, et al. (2011) Reduced cerebellar left hemisphere and vermal volume in adults with PTSD from a community sample. *J Psychiatr Res* 45: 1627–1633.
- Torvik A, Torp S (1986) The prevalence of alcoholic cerebellar atrophy. A morphometric and histological study of an autopsy material. *J Neurol Sci* 75: 43–51.
- Kühn S, Romanowski A, Schilling C, Mobscher A, Warbrick T, et al. (2012) Brain grey matter deficits in smokers: focus on the cerebellum. *Brain Struct Funct* 217: 517–522.
- Van Haren NE, Koolschijn PC, Cahn W, Schnack HG, Hulshoff Pol HE, et al. (2010) Cigarette smoking and progressive brain volume loss in schizophrenia. *Eur Neuropsychopharmacol* 20: 454–458.
- Costa PT, McCrae RR (1992) Revised NEO Personality Inventory and NEO Five Factor Inventory Professional Manual. Odessa, FL: Psychological Assessment Resources.

17. Hoekstra HA, Ormel J, De Fruyt F (1996) Handleiding NEO persoonlijkheidsvragenlijsten: NEO-PI-R en NEO-FFI. Lisse: Swets Test Services.
18. Kendler KS, Kuhn J, Prescott CA (2004) The interrelationship of neuroticism, sex, and stressful life events in the prediction of episodes of major depression. *Am J Psychiatry* 161: 631–636.
19. Dale AM, Fischl B, Sereno MI (1999) Cortical surface-based analysis. I. Segmentation and surface reconstruction. *Neuroimage* 9: 179–194.
20. Fischl B, Sereno MI, Dale AM (1999) Cortical surface-based analysis. II: Inflation, flattening, and a surface-based coordinate system. *Neuroimage* 9: 195–207.
21. Fischl B, Dale AM (2000) Measuring the thickness of the human cerebral cortex from magnetic resonance images. *Proc Natl Acad Sci U S A* 97: 11050–11055.
22. Segonne F, Dale AM, Busa E, Glessner M, Salat D, et al. (2004) A hybrid approach to the skull stripping problem in MRI. *Neuroimage* 22: 1060–1075.
23. Fischl B, Salat DH, Busa E, Albert M, Dieterich M, et al. (2002) Whole brain segmentation: automated labeling of neuroanatomical structures in the human brain. *Neuron* 33: 341–355.
24. Schraa-Tam CK, Rietdijk WJ, Verbeke WJ, Dietvorst RC, van den Berg WE, et al. (2012) fMRI activities in the emotional cerebellum: A preference for negative stimuli and goal-directed behavior. *Cerebellum* 11: 233–245.
25. Stoodley CJ, Schmahmann JD (2010) Evidence for topographic organization in the cerebellum of motor control versus cognitive and affective processing. *Cortex* 46: 831–844.
26. Baldaçara L, Nery-Fernandes F, Rocha M, Quarantini LC, Rocha GG, et al. (2011) Is cerebellar volume related to bipolar disorder? *J Affect Disord* 135: 305–309.
27. Yates WR, Jacoby CG, Andreasen NC (1987) Cerebellar atrophy in schizophrenia and affective disorder. *Am J Psychiatry* 144: 465–467.
28. Buck R (1999) The biological affects: a typology. *Psychol Rev* 106: 301–336.
29. Schmahmann JD (2000) The role of the cerebellum in affect and psychosis. *J Neurolinguistics* 13: 189–214.
30. Ferrucci R, Giannicola G, Rosa M, Fumagalli M, Boggio PS, et al. (2011) Cerebellum and processing of negative facial emotions: Cerebellar transcranial DC stimulation specifically enhances the emotional recognition of facial anger and sadness. *Cogn Emot* DOI: 10.1080/02699931.2011.619520.
31. Nater UM, Hoppmann C, Klumb P (2010) Neuroticism and conscientiousness are associated with cortisol diurnal profiles in adults—role of positive and negative affect. *Psychoneuroendocrinology* 35: 1573–1577.
32. Pavlik A, Buresová M (1984) The neonatal cerebellum: the highest level of glucocorticoid receptors in the brain. *Brain Res* 314: 13–20.
33. Karatsoreos IN, McEwen BS (2011) Psychobiological allostasis: resistance, resilience and vulnerability. *Trends Cogn Sci* 15: 576–584.
34. Haines DE, Dietrichs E (1984) An HRP study of hypothalamo-cerebellar and cerebello-hypothalamic connections in squirrel monkey (*Saimiri sciureus*). *J Comp Neurol* 229: 559–575.